



FORTHCOMING ARTICLES

Osteoradionecrosis: Case Report

Extraoral Bone Exposure as a Result of Osteoradionecrosis in Submandibular Gland Cancer Patient



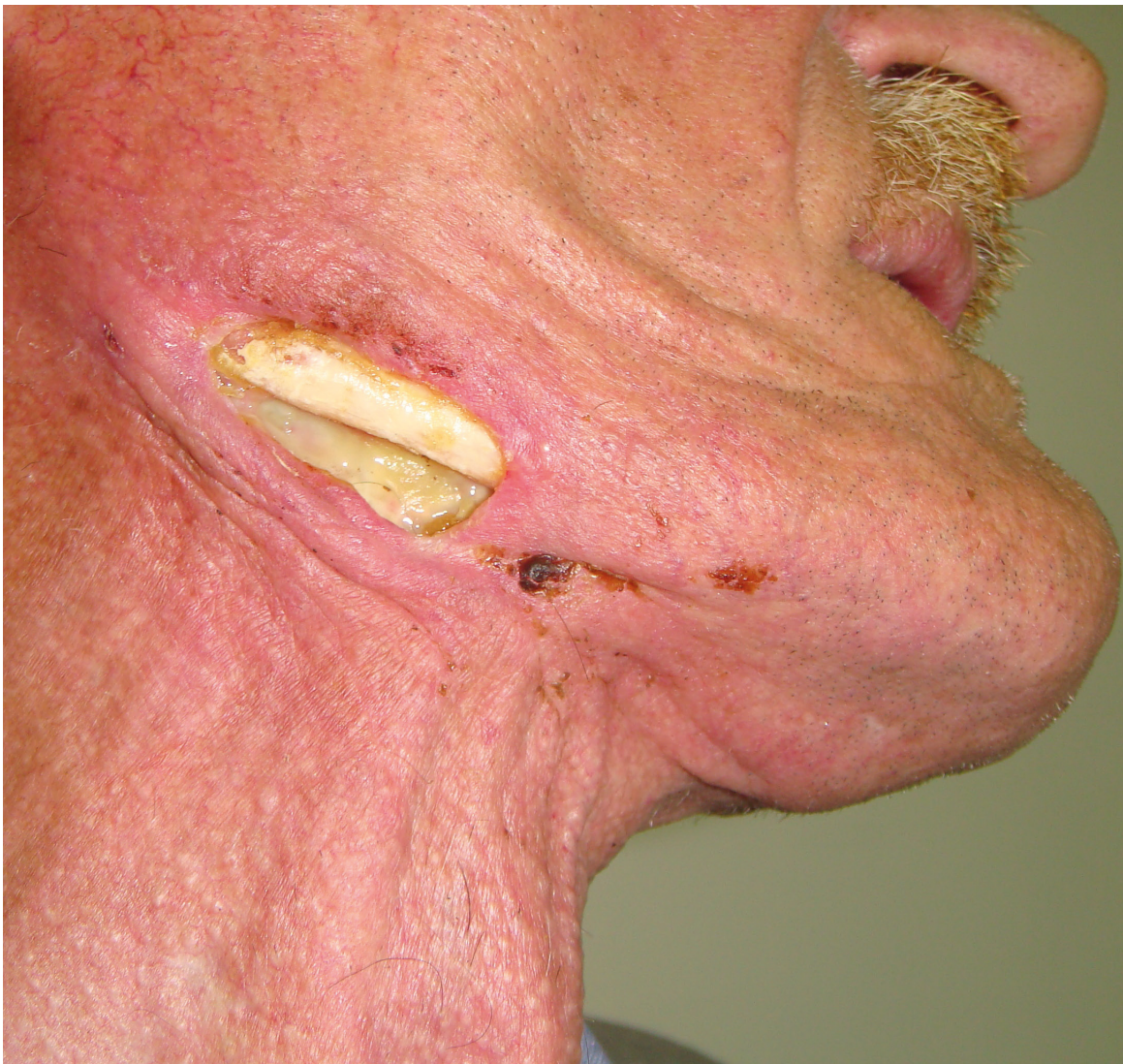

<http://dx.doi.org/10.23999/j.dtmp.2019.9.6>.

dtjournal.org